

PHOTOS: COSMETIC [SEE ALL]

## Lower Eyelid Blepharoplasty Gallery

---

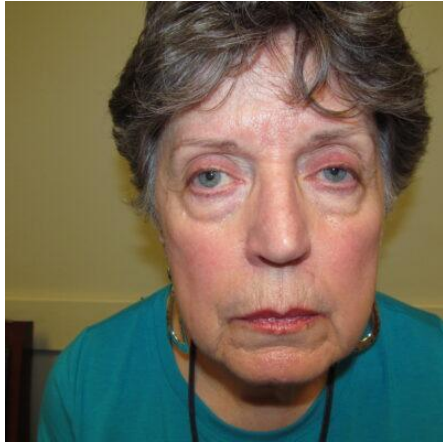

*Before*

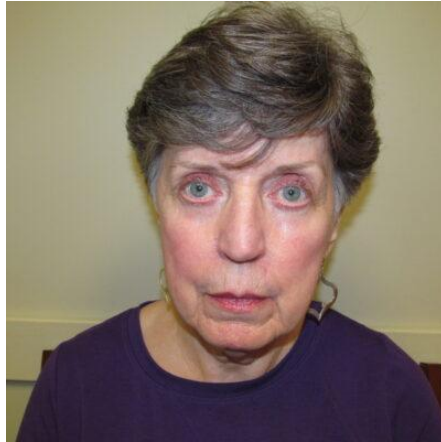

*After*

ptosis repair, lower eyelid blepharoplasty, CO2 laser resurfacing eyes



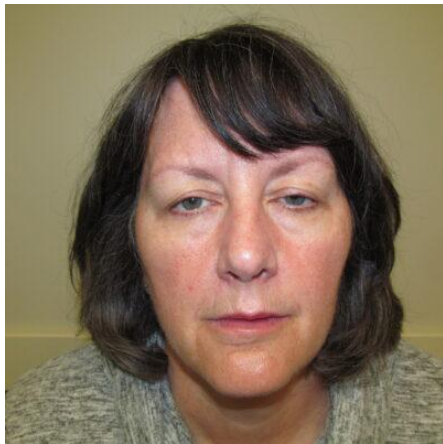

*Before*

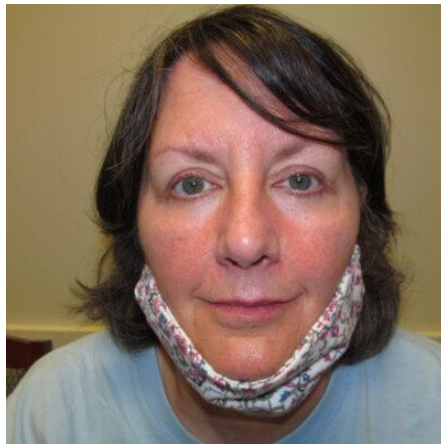

*After*

---

ptosis repair, lower eyelid blepharoplasty, CO2 laser resurfacing eyes

---



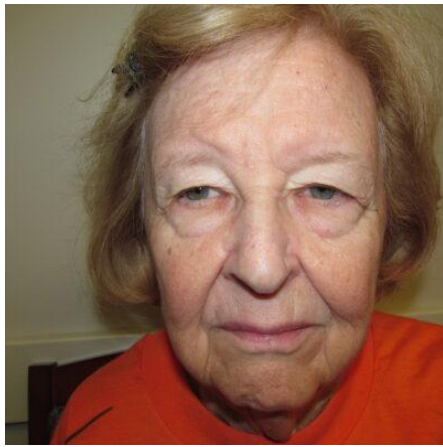

*Before*

*After*

---

ptosis repair, lower eyelid blepharoplasty, CO2 laser resurfacing eyes

---



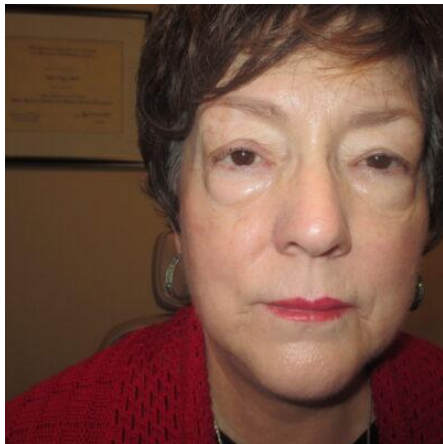

*Before*



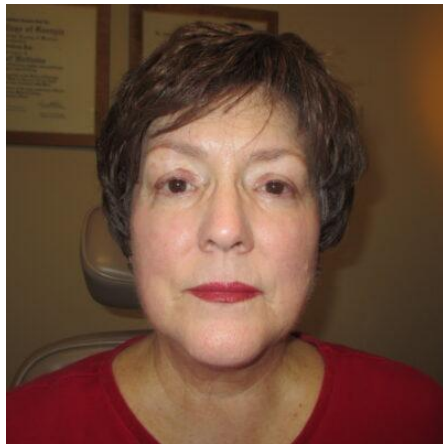

*After*

---

ptosis repair, lower eyelid blepharoplasty, CO2 laser resurfacing eyes

---



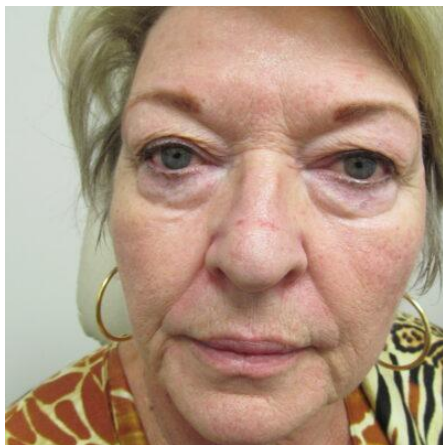

*Before*



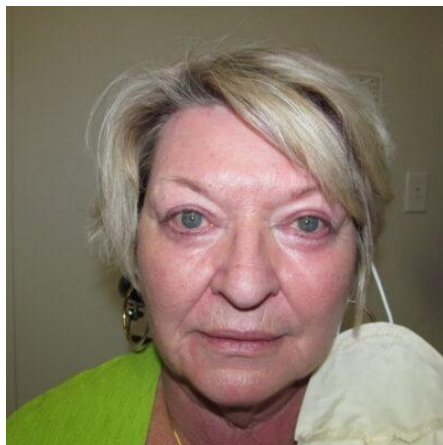

*After*

---

ptosis repair, lower eyelid blepharoplasty, CO2 laser resurfacing eyes & face

---



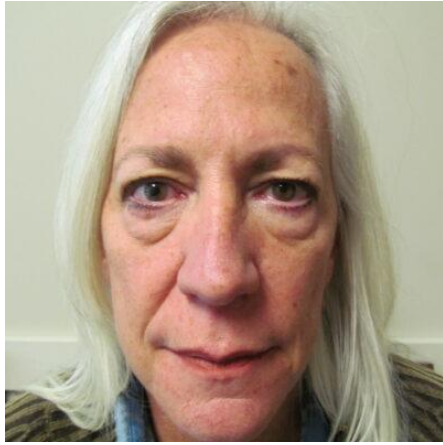

*Before*

*After*

---

ptosis repair, lower eyelid blepharoplasty, CO2 laser resurfacing eyes & face

---



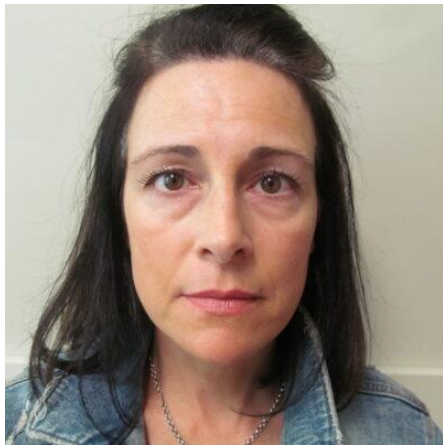

*Before*

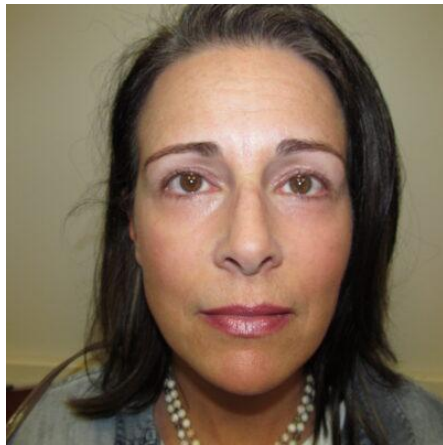

*After*

---

upper eyelid blepharoplasty, bilateral lower lid blepharoplasty, CO2 laser resurfacing eyes

---



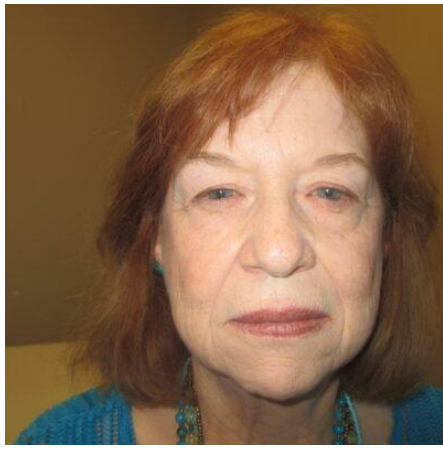

*Before*



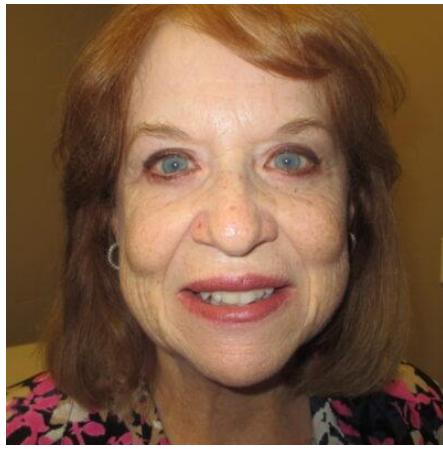

*After*

---

bul ptosis, bilateral lower eyelid blepharoplasty with skin excision

---



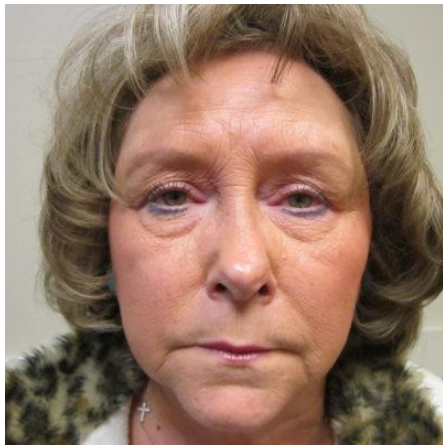

*Before*



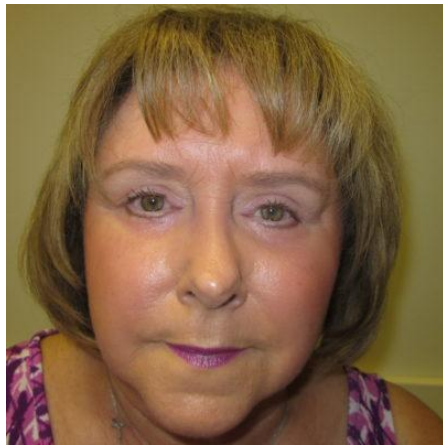

*After*



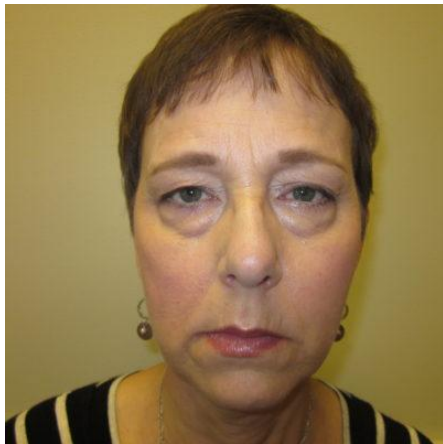

*Before*



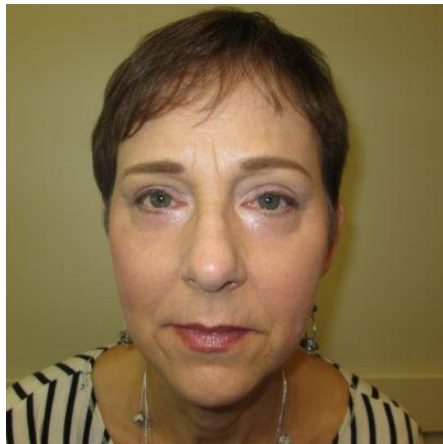

*After*



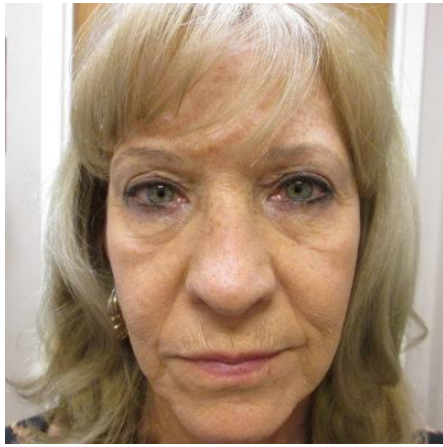

*Before*



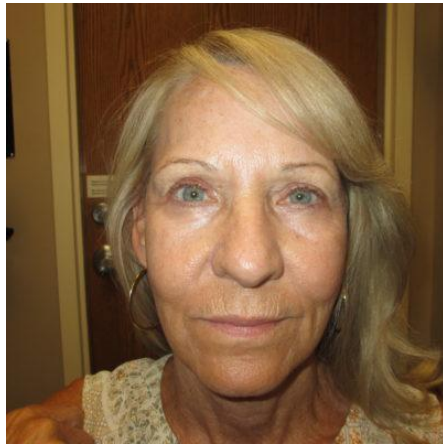

*After*



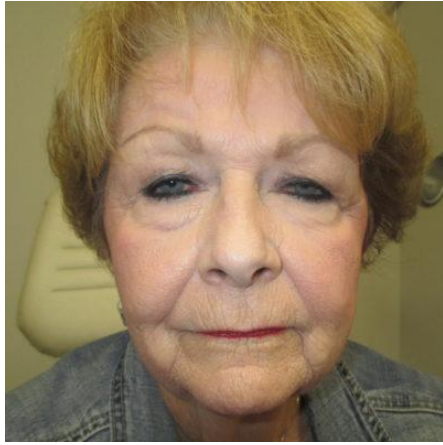

*Before*



*After*



*Before*



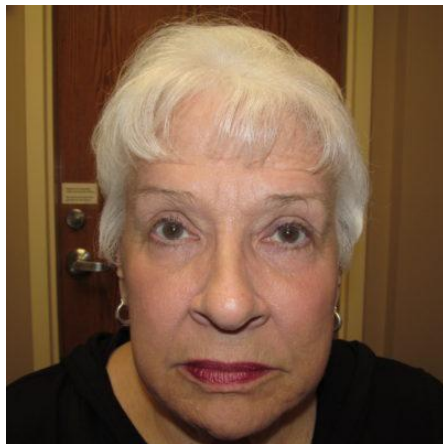

*After*



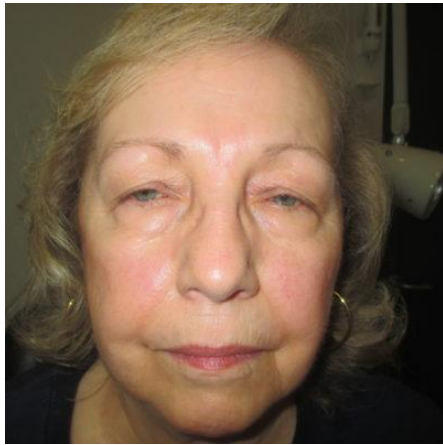

*Before*



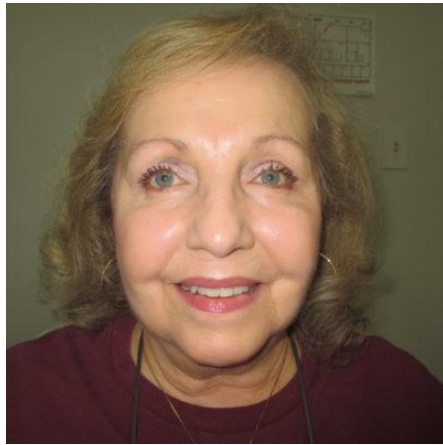

*After*

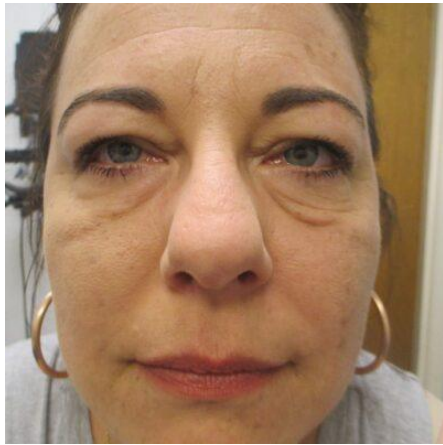

*before*

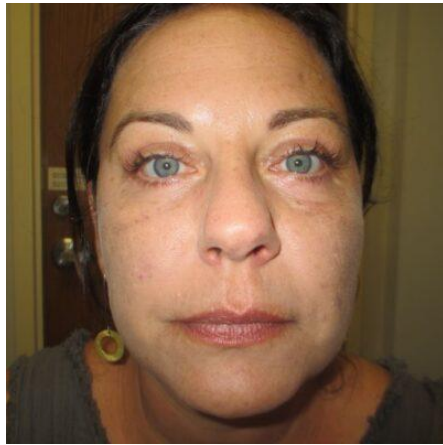

*after*

**bilateral upper eyelid ptosis repair, bilateral lower eyelid blepharoplasty with orbicularis slings & tendon repair**

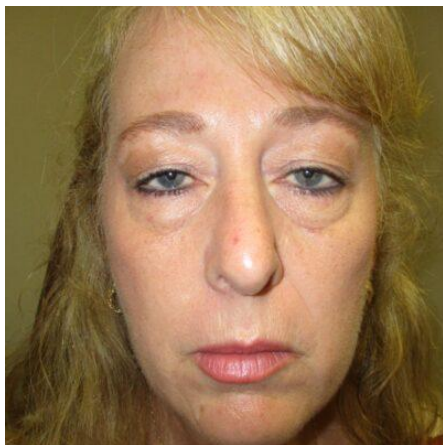

*before*

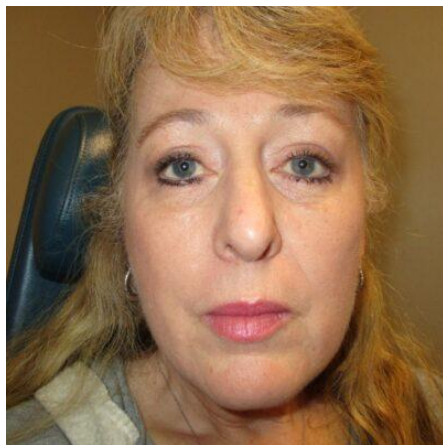

*after*

bilateral upper eyelid ptosis repair, bilateral lower eyelid blepharoplasty with orbicularis slings & tendon repair



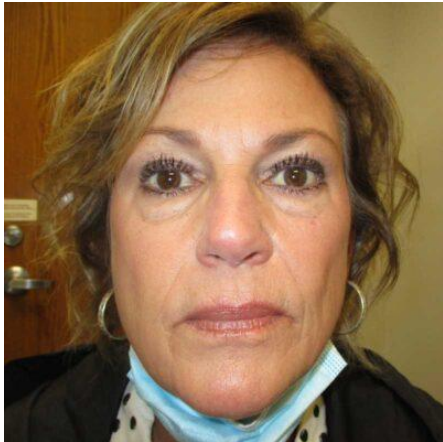

*Before*



*After*



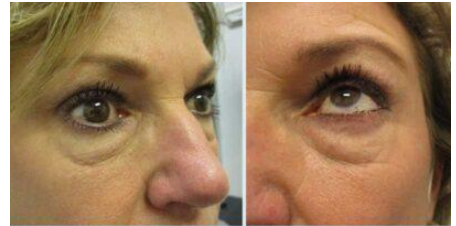

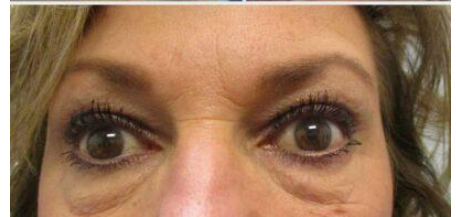

*Before*



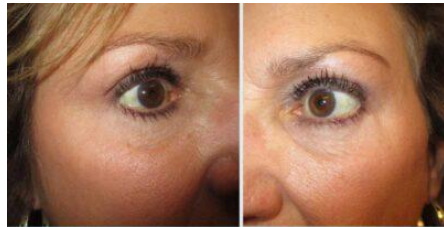

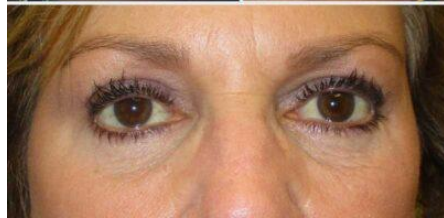

*After*

Bilateral upper eyelid blepharoplasty, bilateral lower eyelid blepharoplasty with orbicularis slings and tendon re-enforcement



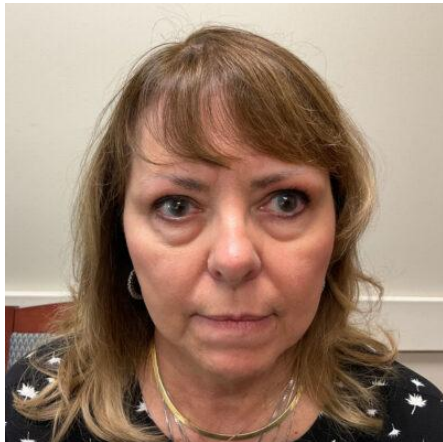

*Before*



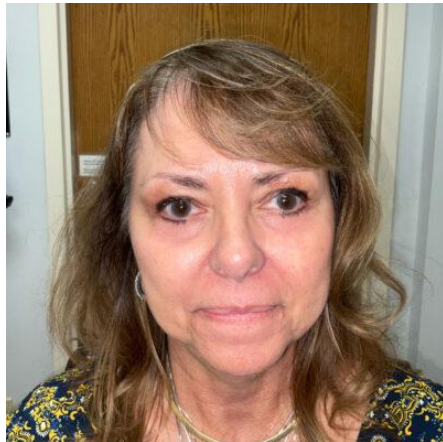

*After*

After bilateral lower eyelid blepharoplasty, CO2 laser resurfacing of eyes

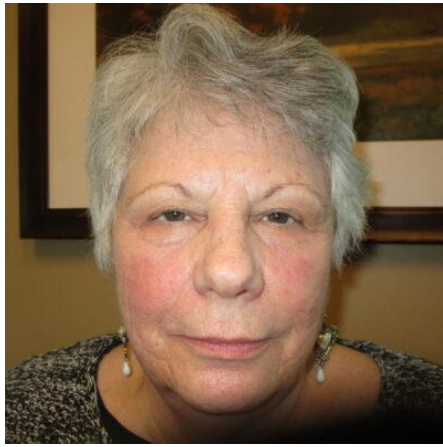

*Before*



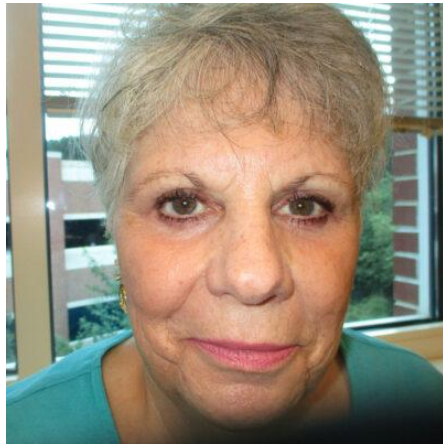

*After*

Bilateral upper lid ptosis repair, bilateral lower lid blepharoplasty, CO2 laser resurfacing full face

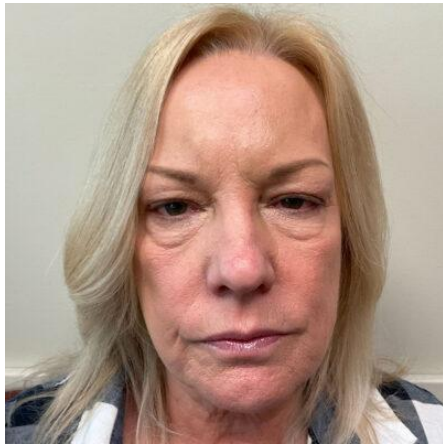

*Before*



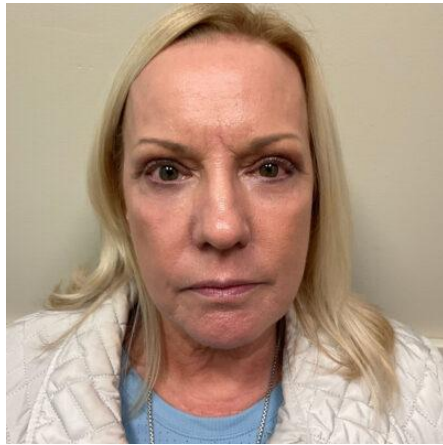

*After*

After bilateral upper lid ptosis repair, bilateral lower lid blepharoplasty, CO2 laser resurfacing of eyes



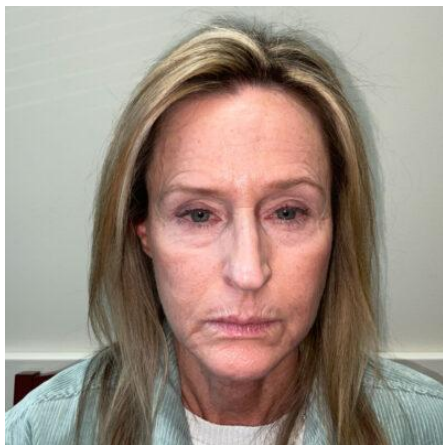

*Before*



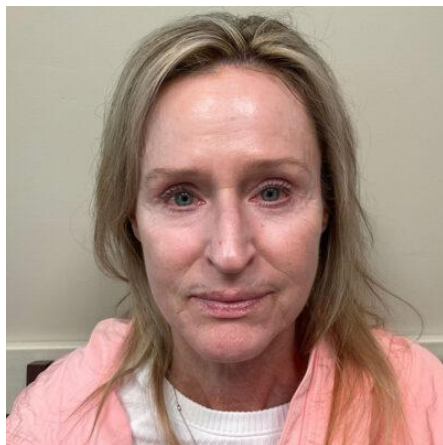

*After*



Bilateral upper lid ptosis repair, bilateral lower lid blepharoplasty, canthoplasty, CO2 laser full face



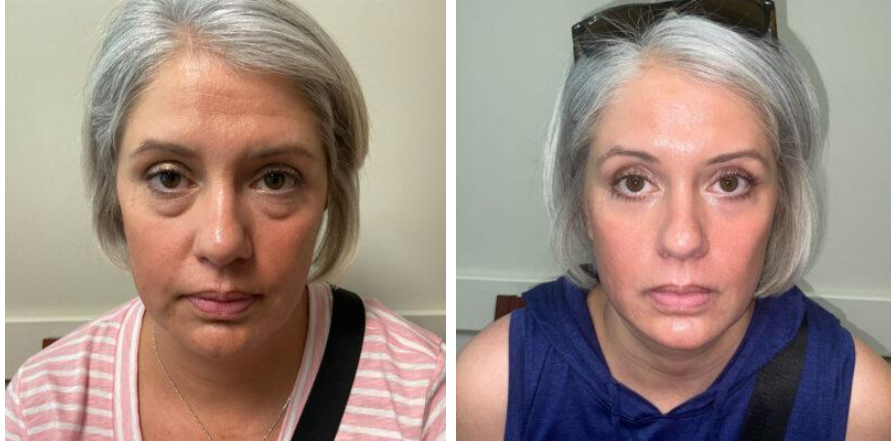

*Before*

*After*

Bilateral lower lid blepharoplasty, canthoplasty, CO2 laser resurfacing eyes



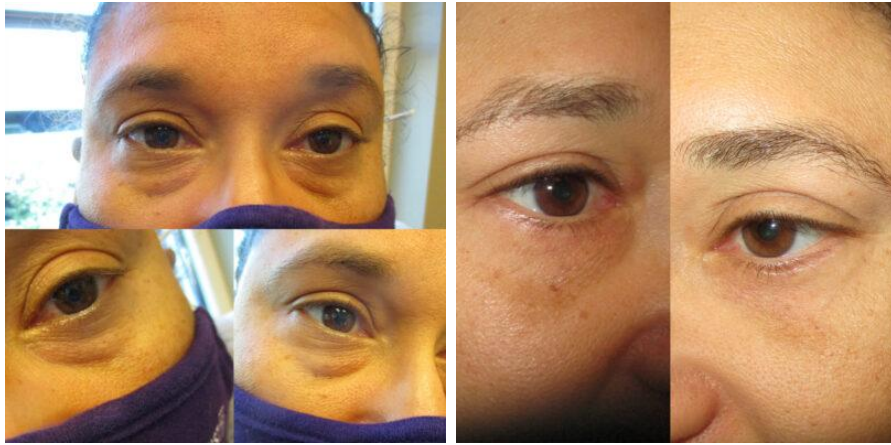

*Before*

*After*

Bilateral lower lid blepharoplasty with fat transfer



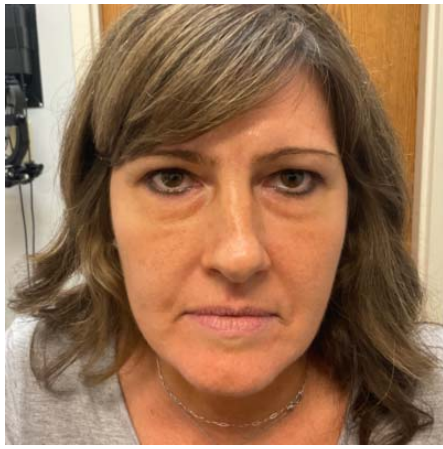

*Before*



*After*

Bilateral lower lid blepharoplasty, canthoplasty, CO2 laser eyes



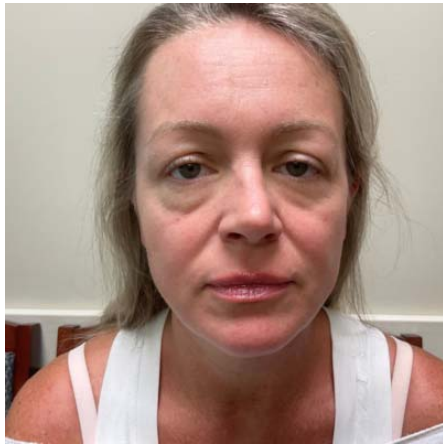

*Before*



*After*

Bilateral lower lid blepharoplasty, canthoplasty, CO2 laser eyes



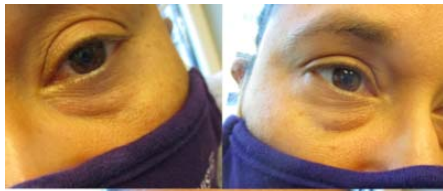

*Before*



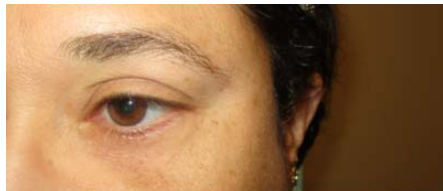

*After*

Bilateral lower lid blepharoplasty, with fat transfer

---

## Photos: Cosmetic

[Asian Blepharoplasty Gallery](#)

[Direct Festeonectomy Gallery](#)

[Treating Complications Gallery](#)

[Lower Eyelid Blepharoplasty Gallery](#)

[Endoscopic Browlift Gallery](#)

[CO2 Laser Resurfacing Gallery](#)